

Bloqueos ecoguiados para incisiones abdominales

T. Fernandez de Casadevante Etxezarreta, A. Arteché Nosellas, G Etxeberria Larreina, L. Fontaneda Abrego, S. Eizaguirre Orbegoza, C. Yarnoz Ruiz. A. Abad Motos

Anestesia y Reanimación, H.U. Donostia

INCISIONES EN LÍNEA MEDIA

SUPRAUMBILICAL



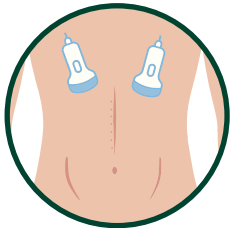

INFRAUMBILICAL



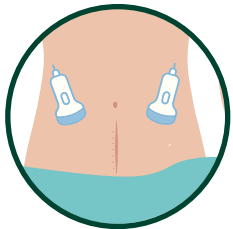

LAPAROTOMÍA MEDIA COMPLETA



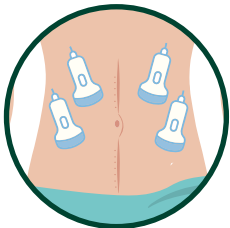

TAP SUBCOSTAL BILATERAL



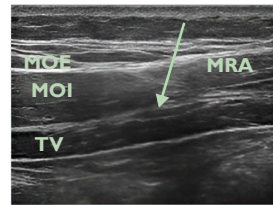

TAP LATERAL BILATERAL

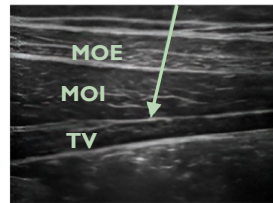

TAP SUBCOSTAL + LATERAL BILATERAL

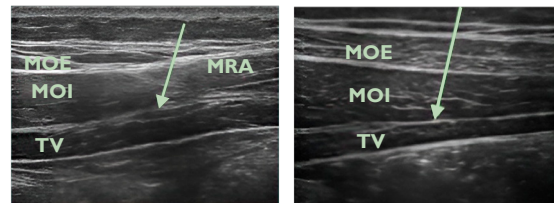

INCISIONES HORIZONTALES/OBLÍCUAS

SUBCOSTAL



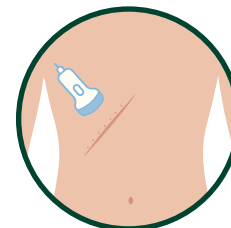

INGUINAL OBLÍCUA



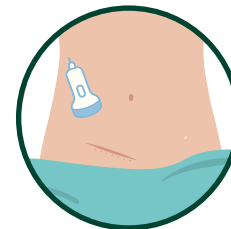

PFANNESTIEL



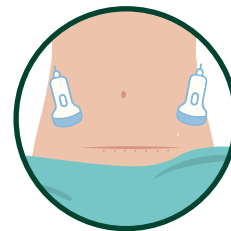

OBLICUO EXTERNO - INTERCOSTAL



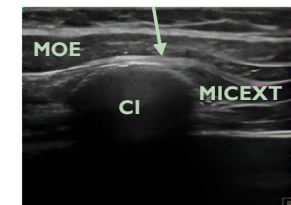

TAP ILIOINGUINAL - ILIOHIPOGÁSTRICO



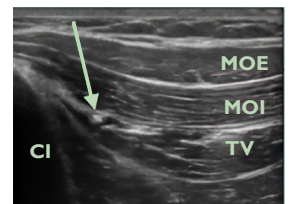

TAP ILIOINGUINAL - ILIOHIPOGÁSTRICO



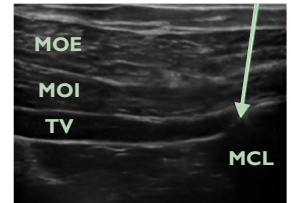

MOE: músculo oblicuo externo
MOI: músculo oblicuo interno
TV: músculo transverso
MCL: músculo cuadrado lumbar

MRA: músculo recto del abdomen
MICEXT: músculo intercostal externo
CI: cresta ilíaca